## **Quiz: Electrophysiology**

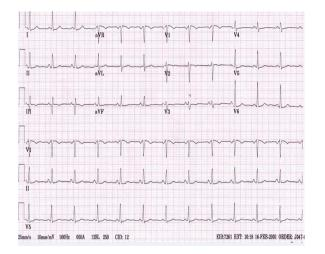

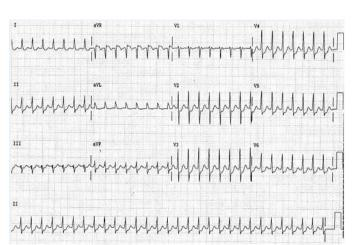

Figure 2.Twelve-lead ECG taken during supraventricular tachycardia (paper speed 25 mm/s)

Figure 1. Twelve-lead resting ECG (paper speed 25 mm/s) showing normal sinus rhythm with a short PQ interval, but there is no clear "Delta" wave in any lead

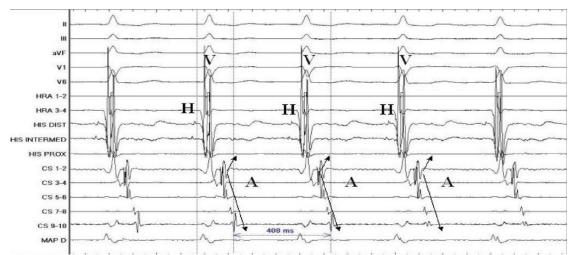

Figure 3. Intracardiac recordings taken during the electrophysiology study (paper speed 100 mm/s) Five surface ECG (I,II,III,AVF, V1,V2)/ HRA in the right ventricle, HIS bundle region (HISd,HISi,HISp)/ Decapolar CS cathether (CS 1-2 is the distal pole)/ MAPd bipolar recording from the mapping catheter, MAPd located in the anterior part of the mitral valve

## What are the likely possibilities?

- A. AVNRT
- B. Concealed left accessory pathway
- C. Right-sided accessory pathway
- D. Atrial flutter with 1:1 conduction

Ayan Abdrakhmanov, Zhandos Esilbayev Department of Interventional Arrhythmology National Research Cardiac Surgery Center Nur-Sultan, Kazakhstan **Peer-review:** Internal **Authorship:** A.A. and Z.E. equally contributed to preparation of quiz **Conflict of interest:** None to declare **Acknowledgement and funding:** None to declare

Address for Correspondence: Ayan Abdrakhmanov, Department of Interventional Arrhythmology, National Research Cardiac Surgery Center Nur-Sultan, Kazakhstan, Email: <u>ayan-3@mail.ru</u>

Received 24.01.2019 Accepted: 25.01.2019 Copyright © 2019 Heart, Vessels and Transplantation doi: 10.24969/hvt.2019.131