CONFERENCE PAPER

Aorto-right ventricular tunnel originating from left coronary sinus: a case report

Bebezov I.H., Abdyldaev I.Z., Cholponbaev D. Ch., Chevgun S.D., Chukubaev M.A., Daniyarov B.S., Kaliev T.B., Nurbekov K.N. International School of Medicine, Bishkek, Kyrgyzstan

Abstract

This report describes an extremely rare case of an aorto-right ventricular tunnel originating from the left coronary sinus with abnormality of left coronary artery in the 11-year-old child.

Key words: Aorto-right ventricular tunnel, coronary sinus

(Heart Vess Transplant 2019; 3: 177-80. doi: 10.24969/hvt.2019.148)

Introduction

Aorto-right ventricular tunnel is an extremely rare anomalous communication between aorta and the right ventricular cavity (1-18). This defect was first reported by K. Hart (1905) and J. Edwards (1961), and was given a term by Levi et al. as an aorto-ventricular tunnel in 1963 (13). To date, approximately 147 such cases have been reported (11). The cause of this defect is unknown. Incidence of its development is about 0.1% of all diagnosed congenital heart defects (16, 17).

This is a pathology in which there is an abnormal communication between ascending aorta and one of ventricles of human heart with a pathological retrograde blood flow from the aorta to the ventricle, followed by hypertrophy and dilatation of the ventricle, and severe heart failure, which leads to death in the first months of life. Also, it can cause severe aortic valve insufficiency, if child grows to an older age (2, 10).

Case report

An 11 years old boy was admitted with complaints of dyspnea. Complaints intensified for 2 months. Physical examination: Rhythmic heart sounds, heart rate at admission 90 beats per minute. Systolic and diastolic murmur at the apex. Blood pressure 90/60 mmHg. There was no hepatomegaly. ECG changes on admission: sinus rhythm, signs of concomitant hypertrophy of both ventricles.

Echocardiography findings

Diameter of the ascending aorta is 28 mm and in the sinus of Valsalva- 36 mm. Minimal tricuspid, aortic and mitral valves regurgitation. Left atrium cross dimension-29mm. Right atrium was moderately dilated. LV: end-diastolic dimension (EDD) -55 mm and end-systolic dimension (ESD)-33 mm. Ejection fraction (EF) - 69% by Teichholz formula. Right ventricle (RV) cross dimension - 27 mm. Systolic pulmonary artery pressure (PAP) - 40 mm Hg. A collector with the diameter of 6-7 mm is visualized at the ostium of the left coronary artery (LCA).

Angiography data

The left main coronary artery with the diameter of 11 mm. Left anterior descending (LAD) artery without stenosis. An extended collector (diameter-13 mm), is visualized instead of left circumflex artery (LCx) and opened in RV through interventricular septum. Right coronary artery (RCA) without stenosis.

CT -angiography data

Left pulmonary artery was moderately hypoplastic and signs of pulmonary hypertension and cardiomegaly (RV hypertrophy) were identified. Pulmonary veins drained in the left atrium. There are no data for atrial, ventricular septal defect and patent ductus arteriosus. A collector (tunnel) from the left coronary sinus along the posterior surface of the heart, 27 mm in diameter, was visualized. Tunnel opened in the inlet portion of the right ventricle cavity (Fig. 1).

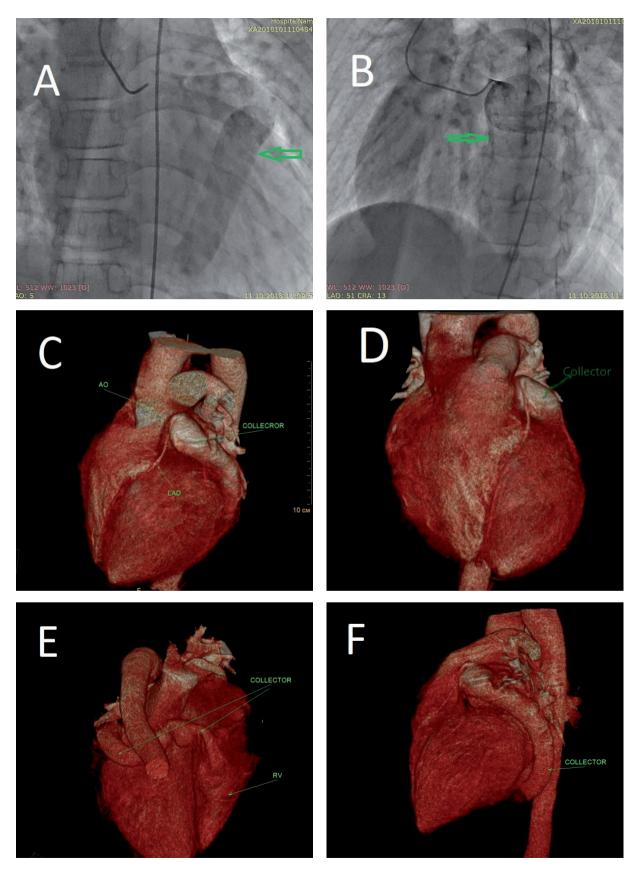

Figure 1. A (arrow – tunnel), B (arrow – LAD) - Angiography data. C,D,E,F - CT –angiography data. CT - computed tomography, LAD -left anterior descending artery

After the preparation and informed consent an open procedure has been performed: the distal portion of the aortoright ventricular tunnel was sutured under cardiopulmonary bypass and normothermia. The ascending aorta was opened after aortic clamping. The tunnel orifice was detected at the left coronary artery normal disposition, about 25x30 mm in diameter. LCA originated 30-40 mm below the orifice; it was not possible to perform plastic surgery. It was decided to close the right ventricular end of the tunnel and access through

RA. Tunnels orifice in RV was situated from the septal cusp papillary muscles of the RV, reached the fibrous annulus, and continued along to the commissure between the anterior and posterior cusps. Orifice was sutured with a continuous stitch and additional figure-of-eight plication on pledgets. There were no complications in postoperative period. After ten days, a repeated coronary angiography showed minimal residual flow along the posterior RV wall through an aortoright ventricular tunnel.

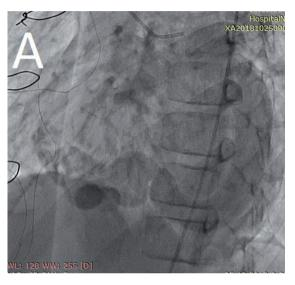

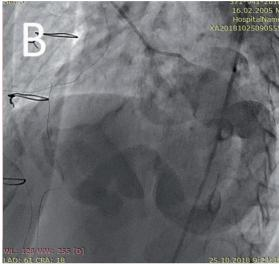

Figure 2. A, B - Angiography data 10 days after. There is functioning aorto-right ventricular tunnel, visualized accumulation of contrast agent in stitches area in the right ventricle and flow through the suture.

After 6 months of follow up CT, angiography showed a residual empty space about 5 mm at the site of postoperative sutures. However, according to echocardiography data, RV dimensions were unchanged and pulmonary hypertension

slightly decreased (RV 27 mm, Syst. PAP 35 mm Hg). That was considered as a positive effect necessitating the continuation of long-term follow- up and no need for additional intervention.

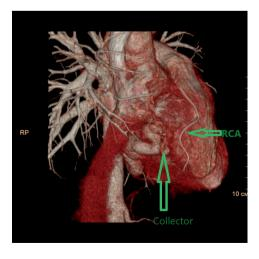

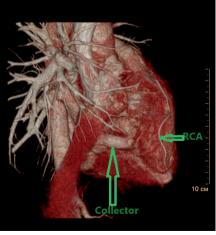

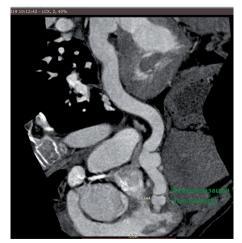

Figure 3. Six - month follow up CT –angiography.

CT - computed tomography

Discussion

According to the literature most common tunnel orifice originating from the right coronary sinus (about 80% of cases) (2-8). In this case, it is necessary to differentiate with fistulas. Depending on the terminating of tunnel, there are aortic left ventricular tunnel and aortic right ventricular tunnel. The most common aortic left ventricular tunnel, incidence of which is more than 90% (2-4). The aortic right ventricular tunnel is the rarest form of pathology in this group. Tunnels and fistulas most frequently are associated with aortic valve and CA abnormalities (45% of cases) (6-14).

Hovaguimian et al. in 1988 proposed the classification of aortic ventricular tunnels (10). This classification includes 4 types: a simple tunnel with a slit like opening at the aortic end; no aortic valve distortion; a large extracardiac aortic wall aneurysm of the tunnel with an oval opening at the aortic end, with or without valvular distortion; intracardiac aneurysm of the septal portion of the tunnel, with or without right ventricular outflow tract obstruction; types II and III combined.

There are two types of surgical treatment of such pathologies: open surgery and endovascular transcatheter closure of the tunnel with special closure devices (1). The open techniques for the tunnels can include closure of the aortic opening either by direct suture or with a patch; closure of the ventricular end of the tunnel; obliteration of the tunnel and closure of both orifices (aortic and ventricular) (18).

In our case an open procedure was performed: the tunnel distal orifice closure, which was subsequently recanalized.

Conclusion: The aorto-right ventricular tunnel with the associated LCA anomaly is a very rare abnormality that is found in clinical practice. In our case, open surgical intervention was performed under cardiopulmonary bypass. The RV orifice of tunnel was sutured through the right atrial access. There is also an opinion about the opportunity of the distal tunnel portion closure with occluder implantation, which can lead to complete occlusion.

Conflict of interest: None to declare

Authorship: B.I.H., A.I.Z., Ch. D. Ch., Ch. S. D., Ch.M. A., D. B.S., K.T.B., N. K.N. equally contributed to management of patient and preparation of case report, with fulfillment of all authorship criteria

Acknowledgement and funding: None to declare

References

 Kathare P, Subramanyam RG, Dash TK, Muthuswamy KS, Raghu K, Koneti NR. Diagnosis and management of aorto-left ventricular tunnel. Ann Pediatr Card 2015; 8: 103-7.

- 2. Mueller C, Dave H, Prêtre R. Surgical repair of aorto-ventricular tunnel. Cardiothorac Surg. 2012: 2012 mms006.
- 3. Burkhardt BE. Aorto-right ventricular tunnel causing functional tricuspid atresia. Circulation 2012; 125: e591-4.
- 4. McKay R. Aorto-ventricular tunnel. Orphanet Journal of Rare Diseases. 2007; 2: 41-6.
- Corno AF, Durairaj S, Anderson RH. Aorto-right ventricular tunnel in transposition of the great arteries. Front Pediatr 2018; 6: 30.
- Yildirim A, Erek E, Uslu Z, Saygili A, Karaagac AT. Aorto-left ventricular tunnel originating from the left coronary sinus with aortic aneurysm in an 11-year-old boy. Tex Heart Inst J 2013; 40: 91–94.
- 7. Hruda J, Hazekamp MG, Sobotka-Plojhar MA, Ottenkamp J. Repair of aorto-right ventricular tunnel with pulmonary stenosis and an anomalous origin of the left coronary artery. Eur J Cardiothorac Surg 2002; 21: 1123-5.
- 8. Ono M, Goerler H, Boethig D, Breymann T. Surgical repair of aorticoleft ventricular tunnel arising from the left aortic sinus. Interact. Cardiovasc Thorac Surg 2008; 7: 510–2.
- 9. Nezafati MH, Maleki MH, Javan H, Zirak N. Repair of aorto-left ventricular tunnel arising from the left sinus of valsalva. J Card Surg 2010; 25: 345-6.
- Hovaguimian H, Cobanoglu A, Starr A. Aortico-left ventricular tunnel: a clinical review and new surgical classification. Ann Thorac Surg 1988; 45:106-12.
- 11. Xie M. Clinical value of diagnosing aortico-left ventricular tunnel by echocardiography. Exp Therap Med 2016; 12: 3315-9.
- 12. Edwards J.E. An atlas of acquired disease of the heart and great vessels. 2nd. Ed, WB Saunders: Philadelphia; 1961: 1142p.
- Levy MJ, Lillehei CW, Anderson RC, Amplatz K, Edwards JE. Aortico-left ventricular tunnel. Circulation 1963; 27: 841–53.
- Martins JD, Sherwood MC, Mayer JE Jr, Keane JF. Aortico-left ventricular tunnel: 35-year experience. J Am Coll Cardiol 2004; 44: 446-50.
- 15. Jayaprakash K, Sebastian GB, George R. Aortico-left ventricular tunnel and bicuspid aortic valve with severe stenosis: a rare combination. Heart Asia 2015; 7: 41–3.
- 16. Perrier SL, Lang J, Jones B, Konstantinov IE. Right coronary artery arising within an aorta-to-left ventricle tunnel: surgical repair in a neonate. Interact Cardiovasc Thorac Surg 2018; 27: 467–8.
- Rodriguez H, Figueroa J, Quibrera JA, Cordova L, Di Sessa T. Surgical repair of aorto-ventricular tunnel: a case report and review of methods. Int J Cardiovasc Dis Diagn 2018; 3: 001-003.
- 18. Fotios A, Hillel L, Meletios A, Daniel L. Aortoleft ventricular tunnel: an alternative surgical approach. Ann of Thorac Surg 2006; 82: 1113–5.