Image with discussion - Innovative technologies

Successful treatment of chronic total occlusion of the coronary arteries through the femoral vein: a novel approach

Marat Aripov¹, Alexey Goncharov², Ayan Abdrakhmanov³, Philip la Fleur⁴

¹Department of Interventional Cardiology, ²Department of Cardiology, and ³Department of Arrhythmology, National Research Cardiac Surgery Center, Nur-Sultan, Kazakhstan

⁴Department of Medicine, Nazarbayev University School of Medicine, Nur-Sultan, Kazakhstan

Abstract

Despite the vessel's inaccessibility to dual coronary angiography and the use of classical routes for retrograde treatment of chronic total occlusion (CTO), the approach through the femoral vein and subsequent transseptal puncture with catheterization of ostium of coronary arteries is a viable treatment approach.

Key words: coronary artery disease, chronic total occlusion, coronary angiography, percutaneous coronary intervention, vascular access, femoral vein, transseptal puncture

(Heart Vessels Transplant 2021; 5: doi: 10.24969/hvt.2021.283)

Pooled data from registries and meta-analyses show that some patients benefit following the treatment of CTO (1, 2). When the antegrade approach is not attainable, the retrograde technique represents an additional option. The retrograde methods require engagement of both the right and the left coronary arteries but the challenge remains of which alternatives exist if dual coronary angiography is not possible due to peripheral artery disease (PAD)(3).

A 56-year-old male presented with severe angina pectoris and had multiple comorbidities including obesity, diabetes mellitus, hypertension and PAD. His anginal symptoms could no longer be controlled despite optimal treatment with medications. Prior to this hospitalization, he was diagnosed with occluded right coronary artery (RCA) with viable myocardium in the inferior wall (Fig. 1A).

During previous hospitalizations, the antegrade approach was attempted twice without success. We found that the left subclavian artery and the infrarenal aorta were occluded (Fig. 1B,1C). This new finding led us to believe that the retrograde method of CTO was inappropriate, but we subsequently determined that the retrograde method could be still applied using the femoral vein. The delivery system SwartzTMBraded transseptal guiding introducer was introduced into the right femoral vein and a transseptal puncture was performed. Utilizing the introducer, a guidewire was advanced through the left atrium and into the left ventricle and then into the ascending aorta. The left coronary artery was engaged with a 6 Fr JL 6.0 guiding catheter (Terumo, Fig. 1D, Fig.2).

This allowed the wire (Sion, Asahi) (Fig. 2) and the microcatheter (Finecross, Terumo) to reach the distal part of the occluded segment of the RCA. After changing this wire to Gaia third (Asahi), the occluded segment and the ostium of the RCA were successfully penetrated using the CART technique. Finally, RCA angioplasty was performed, and drug-eluting stents (Resolute Onyx 3.0-33, 3.0-28) were deployed. The delivery system SwartzTM Braded transseptal guiding introducer was removed as is usual without closing of puncture (4). Significant postprocedural improvement in angina symptoms was noted by the patient. Two days following this procedure, the patient was discharged in a good condition.

Received: 01.09.2021 Revised: 08.11.2021 Accepted: 09.11.2021 Copyright ©2021 Heart, Vessels and Transplantation

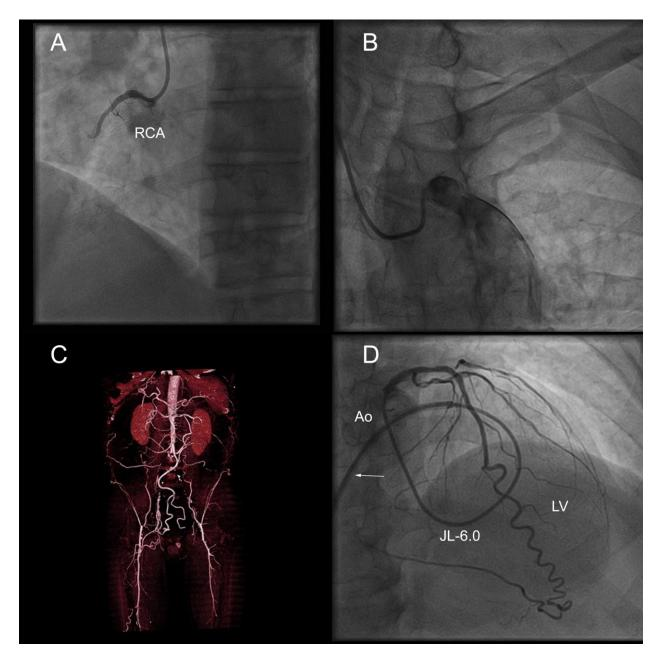

Figure 1. A) The chronic total occlusion of RCA (right coronary artery); B) The occluded left subclavian artery C) The occluded infrarenal abdominal aorta D) The catheterization of left coronary artery

The arrow shows the delivery system SwartzTM Braded transseptal guiding introducer in the left atrium. Utilizing this introducer, a guiding catheter JL 6.0 was advanced through the left atrium and into the left ventricle and then into the ascending aorta. In such a way, the left coronary artery was engaged. JL 6.0 guiding catheter, LV (left ventricle), Ao (aorta).

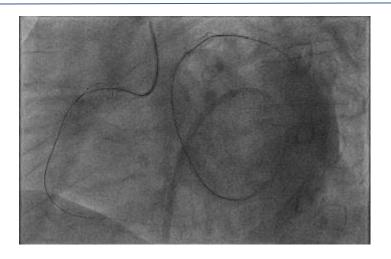

Figure 2. The retrograde wiring of RCA RCA-right coronary artery

We demonstrated that in cases when the antergrade access to CTO is not possible, femoral vein retrograde access with transseptal puncture with coronary intervention and stenting can be used successfully.

Note: the authors have removed all personal details of a patient included in any part of the article and in materials (including all illustrations and videos).

Ethics: Informed consent was obtained from patient before all procedures

Peer-review: External and internal Conflict of interest: None to declare Authorship: M.A., A.G., A.A., P. L.F. are equally contributed to the ,management of patients and preparation of manuscript and fulfilled all authorship

Acknowledgement and Funding: None to declare

References

1.Brilakis ES, Mashaekhi K, Tsuchikane E, Rafeh NA, Alaswad K, Araya M, et al. Guiding principles for chronic total occlusion percutaneous coronary intervention. A

Global Expert Consensus Document. Circulation 2019; 140: 420–33.

- 2. van Veelen A, Elias J, van Dongen IM, Hoebers LPC, Henriques JPS. Percutaneous coronary intervention versus medical therapy for chronic total coronary occlusions: a systematic review and meta-analysis of randomized trials. Neth Heart J 2021; 29: 30–41.
- 3.Werner GS, Martin-Juste V, Hildick-Smith D, Boudou N, Sianos G, Gelev V, et al.; EUROCTO trial investigators. A randomized multicenter trial to compare revascularization with optimal medical therapy for the treatment of chronic total coronary occlusions. Eur Heart J 2018; 39: 2484-93.
- 4. Marie VA, Rhodes JF. Current indications and contraindications for transcatheter atrial septal defect and patent foramen ovale device closure. Am Heart J 2007; 153 (4 Suppl): 81-4. doi: 10.1016/j.ahj.2007.01.011.



Ligurian sea coast (The arm of Meditteranean sea between Corsica Ireland and Liguria, Italian Riviera), Arenzano, Liguria, Italy. Patrizia MIchele, Arenzano, Italy.