# Case report

# Subclavian coronary steal syndrome in a post coronary artery bypass grafting patient: A case report

Rujuta Parikh, Jayal Shah, Abhishek Shah, Riyaz Charaniya\*

Department of cardiology, U. N. Mehta Institute of Cardiology and Research Centre (UNMICRC), Civil Hospital Campus, Asarwa, Ahmedabad-380016, Gujarat, India

### **Abstract:**

Objective: "Subclavian coronary steal" refers to diversion of blood flow from coronary bed to subclavian artery. In patients receiving internal mammary grafts during coronary artery bypass grafting surgery (CABG), aorta and its proximal branches become part of coronary circulation. Atherosclerotic occlusion of subclavian artery can manifest as subclavian coronary steal syndrome and patients may present with angina, myocardial infarction and even sudden cardiac death. The objective of our case report is to identify and present important non-conventional causes of angina for better management of patients.

Case presentation: A 50-year-old, hypertensive, male patient with a prior history of having undergone CABG, presented with CCS class III angina of one-month duration. He was found to have a completely occluded left subclavian artery from origin with retrograde flow of blood in left internal mammary artery from coronary to subclavian artery. Percutaneous transluminal angioplasty with stenting to subclavian artery was performed. Antegrade flow was established and coronary steal through left internal mammarian artery graft was thus abolished with subsequent resolution of symptoms.

**Conclusion:** We have presented a case of refractory angina in post coronary artery bypass grafting patient who was eventually treated with percutaneous stent implantation to treat the subclavian stenosis; and had complete resolution of symptoms post intervention.

Take home message: Patients undergoing CABG should be screened for a possible asymptomatic subclavian stenosis that may become symptomatic after CABG. Also, subclavian coronary steal syndrome should be suspected in patients presenting with refractory angina post CABG.

Key words: coronary steal, post coronary artery bypass grafting, refractory angina, subclavian steal (Heart Vessels Transplant 2023; 7: 10.24969/hvt.2022.385)

### Introduction

Coronary steal refers to the phenomenon of diversion of blood flow away from coronary vasculature. In a patient with a prior history of coronary artery bypass surgery (CABG) with internal mammary graft, subclavian coronary steal occurs due to development of severe stenosis in subclavian artery proximal to the graft. Subclavian stenosis may develop as a result of atherosclerosis, Takayasu arteritis, radiation, fibromuscular dysplasia or extrinsic compression. The proximal subclavian artery is three times more prone to atherosclerosis due to shear stress occurring as a result of acute angulation of subclavian artery from aorta (1). Subsequent reduction in blood flow to upper limb can cause the retrograde blood flow in internal mammary graft from coronary to subclavian artery, thus causing a steal phenomenon (Fig. 1). Herein, we present a case of such coronary steal

presenting to us with refractory angina and

subsequent resolution by percutaneous stenting of subclavian artery.

## Case report

A 50-year-old, hypertensive, male patient with a prior history of non-ST-elevation myocardial infarction (NSTEMI), having undergone coronary artery bypass grafting (CABG) six months previously, presented with angina of one-month duration, in functional class III. Despite being on maximal antianginal therapy in the form of beta blockers, nitrates, nicorandil, trimetazidine and ranolazine, he had persistent chest pain on minimal exertion with radiation to left arm. During CABG he had received left internal mammary artery graft to left anterior descending artery (LAD) and saphenous vein grafts to posterior descending artery (PDA) and obtuse marginal branch (OM).

Address for Correspondence\*: Riyaz Charaniya, Department of Cardiology, U. N. Mehta Institute of Cardiology and Research Centre, Civil Hospital Campus, Asarwa, Ahmedabad-380016, Gujarat, India Email: riyaz.doc@gmail.com Mobile: +919910198836, Fax: +9107922682092

> Received: 12.03.2023 Revised: 25.04.2023 Accepted: 26.04.2023 Copyright ©2023 Heart, Vessels and Transplantation

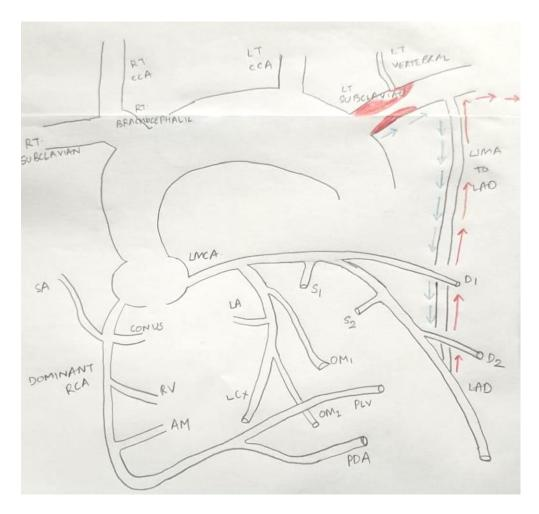

Figure 1. Pathophysiology of subclavian coronary steal syndrome

AM - acute marginal, artery, CABG – coronary artery bypass surgery, CCA - common carotid artery, D – diagonal branch, LA - left atrial branch, LAD - left anterior descending artery, LCx - left circumflex artery, LIMA – left internal mammary artery, LMCA - left main coronary artery, LT - left, OM- obtuse marginal branch, PDA - posterior descending artery, PLV - posterior left ventricular artery, RCA - right coronary artery, RT - right, RV - right ventricle, OM S – septal branch, SA - SA node

\*Blue arrow indicates expected flow through LIMA post CABG, red arrow indicates reversal of blood from coronary to subclavian due to stenosis proximal to LIMA

On physical examination, left radial pulse was absent and right radial pulse had normal volume with equal pulses in both lower limbs. There was no supraclavicular bruit. His electrocardiogram (ECG) showed non-specific ST segment changes (Fig. 2) and echocardiogram showed normal left ventricle size with ejection fraction of 55%. Troponin I was <1.9 ng/mL (negative).

In view of persistent angina, coronary angiogram was done, which showed native triple vessel disease with patent left internal mammary artery (LIMA) to LAD graft with retrograde flow in LIMA from LAD to subclavian artery with completely occluded left subclavian artery from origin (Fig. 3).

Patient was taken for percutaneous transluminal angioplasty (PTA) to subclavian artery. Right femoral artery was accessed and Judkins right catheter was used to cross the lesion with 0.035" Terumo wire. Predilation was achieved with 5x20mm balloon (Fig. 4) and 7x23mm stent (Fig. 5) was deployed in the subclavian artery. Antegrade flow was established and coronary steal through LIMA graft was thus abolished (Fig. 6).

Post procedure, patient had an uneventful recovery with complete resolution of symptoms.

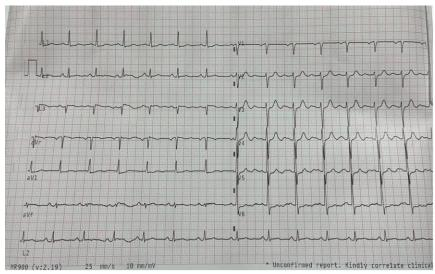

Figure 2. Electrocardiogram on presentation

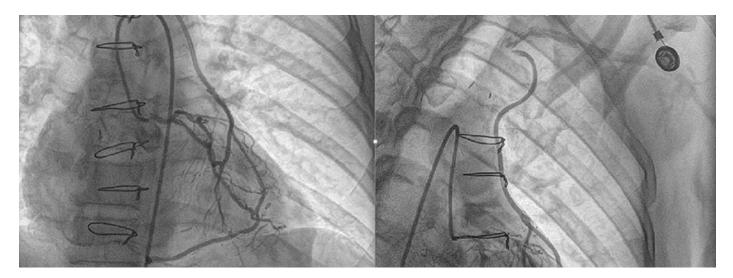

**Figure 3. Retrograde filling of LIMA from LAD to left subclavian artery** LAD – left anterior descending artery, LIMA – left internal mammary artery

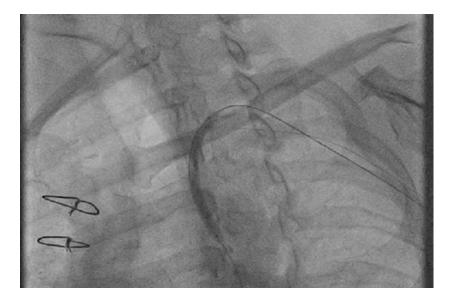

Figure 4. Pre-dilation after crossing of wire

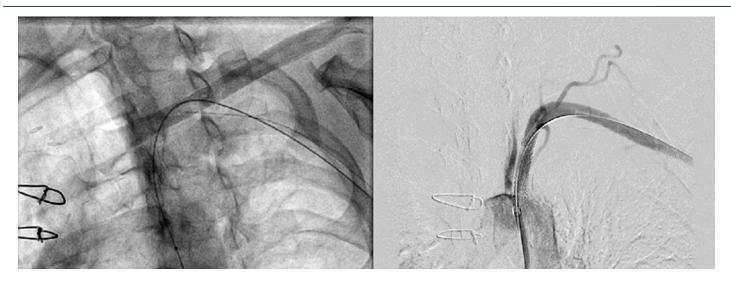

Figure 5. Post stent placement antegrade flow was established in left subclavian artery

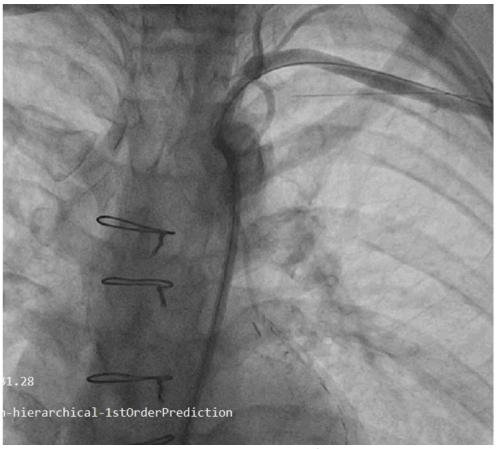

**Figure 6. Subclavian angiogram showing antegrade flow through LIMA to LAD** LAD – left anterior descending artery, LIMA – left internal mammary artery

## Discussion

The prevalence of flow limiting stenosis in subclavian artery has been estimated to be 1.46% in patients planned for CABG (2). Subsequent development of coronary steal syndrome post CABG is a rare complication occurring in 0.44% of patients (3).

Previously similarly reported cases are shown in Table 1

Our case report suggests the importance of screening for subclavian stenosis in patients undergoing CABG and also development of new atherosclerotic subclavian lesion may be suspected in patients presenting with angina post CABG.

Table	Table 1. Previously reported similar cases										
No.	Author and year	Patient details	Pre CABG Subclavian assessment	CABG details	Time interval and symptoms post CABG	Diagnostic modality for SCS	Treatment	Follow- up			
1	Monteagud o-Vela et al <sup>4</sup> , 2023	62 year, male, prediabetes, smoker, STEMI, LVEF 30%	Clinical examination and bilateral equal pulse	LIMA to LAD, SVG to RI and PDA	48 hours, Cardiogenic shock	CAG	Coiling and microvascula r plugging of LIMA with PTCA with sirolimus DES from LMCA to LAD	6 months follow up, NYHA I			
2	Steinberger et al <sup>5</sup> , 2022	73 yo, female, ischemic cardiomyopath y, LVEF 35%, AICD (primary prevention)	Not known	LIMA to LAD, SVG to OM	Angina, sustained VT, ineffective AICD	CAG	PTCA to LAD with DES	Discharg ed			
3	Gill et al, <sup>6</sup> 2022	69 yo, male	Not known	LIMA to LAD	Angina and left arm claudication	СТА	PTA to LSA with atherectomy and filter wires	Discharg ed			
4	Waduud et al <sup>7</sup> , 2018	68 years, male, hypertensive, dyslipidemic, smoker, unstable angina	Clinical examination	LIMA to Diagonal, SVG to LAD, OM and RCA and PTCA to SVG to OM	16 years, anterior wall STEMI	CAG	Primary PTCA to SCG to LAD and PTA to subclavian artery	Discharg ed			
5	Vasigh et al <sup>8</sup> , 2020	64 years, female, diabetic, smoker, dyslipidemic, with h/o PAOD and HFrEF with h/o coronary subclavian steal	Clinical examination	SVG to RCA, D1, LIMA-to- LAD T-graft (radial artery) to LCx followed by PTCA to SVG twice and PTA to LSA	15 years, Inducible ischemia on stress test with technetium 99-m sestamibi	CAG	PTA to LSA, ISR	Discharg ed			
6	Walensi et al <sup>9</sup> , 2021	71 years old, female, h/o AF, hypertension, diabetes, hypercholester olemia, obesity, PAOD, PAH, chronic kidney disease, hepatitis B and ICA stenosis with thrombendarte rectomy	Not known	LIMA to Ramus circumflexus (RCX), RIMA to LAD	11 years, NSTEMI, syncope, chest pain after left arm straining	Duplex ultrasoun d, CTA and CAG	left-sided carotid- subclavian bypass	12 months, NYHA I			

Table 1 - continued											
No.	Author and year	Patient details	Pre CABG Subclavian assessment	CABG details	Time interval and symptoms post CABG	Diagnostic modality for SCS	Treatment	Follow Up			
7	Baghaffar et al <sup>10</sup>	71 year, male, hypertensive, diabetic	Not known	LIMA to LAD, SVG to OM	2 years, NSTEMI with heart failure	CAG	left carotid to subclavian artery bypass	Discharge			
		70 yo, female, hypertensive, h/o, dyslipidemia, diabetic	Not known	LIMA to LAD, SVG to diagonal, OM, and PDA	10 years, NSTEMI with heart failure	CAG	left carotid to subclavian artery bypass	Discharge			

AF – atrial fibrillation, CAG – coronary angiography, CABG – coronary artery bypass surgery, CTA – computed tomography angiography, D – diagonal branch, DES – drug-eluting stent, h/o – history of, HFrEF – hear failure with reduced ejection fraction, ICA – internal carotid artery, LAD - left anterior descending artery, LCx - left circumflex artery, LIMA – left internal mammary artery, LMCA - left main coronary artery, LVEF – left ventricular ejection fraction, NSTEMI – non-ST-elevation myocardial infarction, OM- obtuse marginal branch, PAOD – peripheral arterial obstructive disease, PAH – pulmonary arterial hypertension, PDA - posterior descending artery, PTA – percutaneous transluminal angioplasty, PTCA – percutaneous coronary transluminal angioplasty, RCA - right coronary artery, RI – ramus interventricularis, RIMA- right internal mammary artery, SCS – subclavian coronary steal syndrome, STEMI – ST-elevation myocardial infarction, SVG – saphenous vein graft, yo – years old

Routinely, history and physical examination findings such as history of upper limb claudication, cerebrovascular ischemia, supraclavicular bruit and difference in both upper limb blood pressure >15 mmHg may be useful (11). Duplex imaging can provide reliable information on internal mammary artery diameter, peak systolic blood flow and mean blood flow and has been found to correlate with intraoperative measurements (3). Other methods like computed tomography coronary angiography and magnetic resonance angiography may be used for diagnosis. Definitive diagnosis of subclavian stenosis is made by peripheral angiogram.

Treatment options of coronary subclavian steal syndrome include endovascular or surgical intervention. Percutaneous transluminal angioplasty has a technical success rate of 98% in critical stenosis and 90% in cases of total occlusion. A patency rate of 89% is observed at 3 years follow up (12). Complications like access site hematoma, distal embolization, in-situ thrombosis, dissection and stroke has been reported in 0.9 to 1.4% of patients (12). Restenosis rate was reported to be 12% at 5-year follow up (13).

In patients with lesion length more than 5 cm, severe calcification, and lesion near to ostium of vertebral artery or in patients with concomitant brachiocephalic artery disease, surgical intervention in the form of carotid-subclavian, carotid-axillary or aorto-axillary

bypass may be required. Carotid-subclavian bypass has a 10-year patency rate of 92% (14).

### Conclusion

Subclavian steal occurring from vertebral circulation has been well documented. However, subclavian steal occurring from coronary circulation is not that common an entity. Coronary subclavian steal should be suspected in refractory angina occurring in post CABG patient. Asymptomatic subclavian stenosis should be ruled out in all patients prior to undergoing CABG.

**Take home message:** Patients undergoing CABG should be screened for a possible asymptomatic subclavian stenosis that may become symptomatic after CABG. Also, subclavian coronary steal syndrome should be suspected in patients presenting with refractory angina post CABG.

Ethics: Written informed consent was obtained from patient before all procedures.

Peer-review: Internal and external Conflict of interest: None to declare Authorship: R.P., J.S., A.S, and R.C. equally contributed to the management of patient and preparation of manuscript.

Acknowledgement and funding: This work was supported by U. N. Mehta Institute of Cardiology and Research Centre itself and received no specific grant from any funding agency, commercial or not for profit sectors.

#### References

- 1.Zimmerman NB. Occlusive vascular disorders of the upper extremity. Hand clin 1993; 9: 139-50.
- 2.Van Noord BA, Lin AH, Cavendish JJ. Rates of symptom reoccurrence after endovascular therapy in subclavian artery stenosis and prevalence of subclavian artery stenosis prior to coronary artery bypass grafting. Vasc Health Risk Manag 2007; 3: 759.
- 3.Rossum AC, Steel SR, Hartshorne MF. Evaluation of coronary subclavian steal syndrome using sestamibi imaging and duplex scanning with observed vertebral subclavian steal. Clin Cardiol 2000; 23: 226–9.
- 4.Monteagudo-Vela M, Bastante T, Monguió-Santín E, del Val D, Panoulas V, Reyes-Copa G. Coronary-subclavian steal syndrome: a case report of a rare entity that can become a deadly threat. Eur Heart J Case Rep [Internet]. 2023;7: Available from: www.oup.com/euhj
- 5.Steinberger J, Georgie F, Zughaib M. Coronary subclavian steal syndrome in a 73-year-old woman presenting with angiographically confirmed subclavian artery stenosis proximal to the left internal mammary. Am J Case Rep 2022; 23: e937015-1.
- 6.Gill H, Gill HS, Kotha V. Subclavian atherectomy and angioplasty for coronary subclavian steal syndrome post coronary artery bypass surgery. Radiol Case Rep 2022; 17: 1524–7.
- 7. Waduud MA, Giannoudi M, Drozd M, Malkin CJ, Patel JV, Scott DJA. Coronary subclavian steal syndrome—is there a need for routine assessment for subclavian artery stenosis following coronary bypass surgery? Oxf Med Case Rep [Internet]. 2018; 2018.
- 8. Vasigh M, Martinez F, Ibeche B, Huda S, Kozman H. A case of recurrent coronary subclavian steal syndrome. Cureus 2020; 12:
- 9. Walensi M, Bernheim J, Ulatowski N, Piotrowski M, Karaindros K, Juntermanns B, et al. Atypical and rare cause of myocardial infarction: coronary subclavian steal syndrome (CSSS) treated by a carotid-subclavian bypass in a 71-year-old female patient. J Cardiothorac Surg 2021; 16: 1–5.
- 10.Baghaffar A, Mashat M, EL-Andari R, Precious B, Aliter H, Herman C. Carotid to left subclavian artery bypass grafting for the treatment of coronary subclavian steal syndrome. CJC Open 2022; 4: 647–50.
- 11.Osborn LA, Vernon SM, Reynolds B, Timm TC, Allen K. Screening for subclavian artery stenosis in patients who are candidates for coronary bypass surgery. Catheter Cardiovasc Interv 2002; 56: 162–5.
- 12.Ochoa VM, Yeghiazarians Y. Subclavian artery stenosis: A review for the vascular medicine practitioner. Vasc Med 2011; 16: 29–34.
- 13.Henry M, Henry I, Polydorou A, Hugel M, Michel DH. Percutaneous transluminal angioplasty of the subclavian arteries. Long-term follow up. J Am Coll Cardiol 2010; 55: A160-E1502.
- 14. Younus U, Abbott B, Narasimha D, Page BJ. Coronary subclavian steal syndrome: an unusual cause of angina in a post-CABG patient. Case Rep Cardiol 2014; 2014: 1–6.