Invited Review

Echocardiographic evaluation of heart valve prosthetic dysfunction

Yuriy Ivaniv

Diagnostic Radiology Department, Danylo Halycky National Medical University, Lviv, Ukraine

ABSTRACT

Patients with replaced heart valve submitted to echocardiographic examination may have symptoms related either to valvular malfunction or ventricular dysfunction from different causes. Clinical examination is not reliable in a prosthetic valve evaluation and the main information regarding its function could be obtained using different cardiac ultrasound modalities. This review provides a description of echocardiographic and Doppler techniques useful in evaluation of prosthetic heart valves. For the interpretation of echocardiography there is a need in special knowledge of prosthesis types and possible reasons of prosthetic function deterioration. Echocardiography allows to reveal valve thrombosis, pannus formation, vegetation and such complications of infective endocarditis as valve ring abscess or dehiscence. Transthoracic echocardiography requires different section plane angles and unconventional views. Transesophageal echocardiography is more often used than in native valve examination due to better visualization of prosthetic valve structure and function. Three-dimensional echocardiography could provide more detailed visual information especially in the assessment of paravalvular regurgitation or valve obstruction.

Keywords: Prosthetic heart valves, transthoracic echocardiography, transesophageal echocardiography, prosthetic valves dysfunction, Doppler ultrasound

(Heart Vessels and Transplantation 2018; 2: doi: 10.24969/hvt.2017.46)

The evaluation of the cardiac prosthetic valve is a challenge for the echocardiographic examination. This is partly due to the large variety of prostheses. Since 1950 in the world a big variety of artificial heart valve models have been introduced. In addition, the condition of the patient with replaced valve could be worsening not only because of prosthetic valve dysfunction but also due to other reasons including progressive left or right ventricular failure, arrhythmia, pulmonary hypertension etc. Any of the four native valves can be replaced, moreover the patient may have two or even three valves replaced (1).

There are three main types of mechanical valves, which differ primarily by the construction and functioning of occluders: tilting disk, bileaflet, and ball-and-cage. Monoleaflet tilting disk valves consist of a circular plain occluder which usually opens to the angle 60-80°. Bileaflet valves have occluders presenting by two semilunar disks attached to a rigid ring by tiny hinges (Fig. 1). The opening angle of the discs relative to the ring plane achieves 75-90°, and the orifice of this valve has three parts: the smallest one at the center between the two opened cusps and

two bigger semicircular orifices laterally. Caged-ball valves consist of a silastic ball with a circular metal ring and a cage formed by two or three metal arches (2).

Three different categories of biologic artificial valves are used in cardiac surgery practice: stented. unstented and homograft. These prostheses are produced from biologic tissues and they are less thrombogenic than mechanical valves (3). bioprosthesis consists of flexible leaflets, after their opening a single orifice is formed with a larger area than mechanical valves could create. bioprosthesis consists of three cusps produced from the porcine aortic valve or bovine pericardium, mounted on a metal or polymeric ring. Unstented bioprosthesis are also manufactured from porcine or bovine tissues but do not have rigid stents. Homografts are prepared from cryopreserved human valves.

During the last decade the transcatheter valves are more widely used. They are essentially bioprosthetic valves of special construction allowing implantation in aortic and pulmonary positions using a percutaneous transfemoral or transapical approach (4, 5).

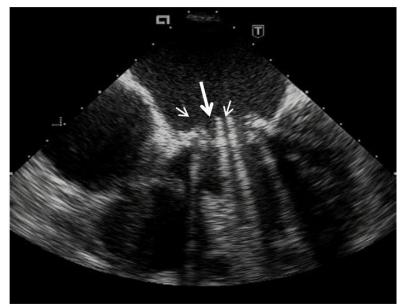

Fig. 1. Transesophageal visualization of prosthetic bileaflet valve opening. Clearly seeing two disks in opened position as a parallel lines with intensive shadowing down. It is also visible three parts of prosthetic orifice: the smallest one at the center between the two opened cusps (long arrow) and two bigger orifices laterally (short arrows).

Valve prostheses may have different sizes, which affects the echocardiographic parameters characterizing the functioning of the valve. The size of the prosthesis is determined by the outer diameter of its ring and is indicated in millimeters. Therefore, this diameter is not the diameter of the opening area of an artificial valve, which is usually smaller.

Dysfunction of the valve prosthesis is a specific pathology that requires a special knowledge regarding the functioning of prosthetic valves, methods of their examination and the causes of prosthetic function disorders (6).

Thrombosis is the main cause of prosthetic heart valve dysfunction. According to various data it occurs in 0.1 – 5.7% of patients per year. In addition, disorders of the prosthetic functioning may occur due to the vegetation growth, the development of ring abscess or pannus formation (7). A reverse flow (regurgitation) through the prosthetic orifice or outside the valve ring (paravalvular regurgitation) could be detected. Extremely rarely a deformation of the closing disk may occur with a violation of its operation.

Because a clinical examination is not sufficient to evaluate a prosthetic valve, several diagnostic methods have been proposed to assess its functional status. The main echocardiographic characteristics of the prosthetic valve functioning are the pressure gradient and the effective orifice area determined by the Doppler method (8). The pressure gradient

depends not only on the normal leaflet or disc opening but also on other factors, in particular hemodynamic situation. Therefore, it is necessary to take into account without excessive anxiety the elevated gradient numbers in a patient with no complains and symptoms of heart function worsening. Flow velocities through prosthetic valves and calculated gradients usually are significantly higher than through healthy native valves (9). These parameters also depend on the blood flow volume, cardiac output, heart rate, the presence of concomitant regurgitation, the size and type of prosthesis, the size of a chamber or vessel the prosthesis is opening in. Even "normal" numbers should be treated with some caution (10). The best approach to avoid serious mistakes is to compare the obtained numbers with the results of previous examinations. It is important for all patients to have measured prosthetic valve function parameters immediately after implantation and before their discharge from the hospital indicated in the medical records (11).

In practice, the mean pressure gradient is more useful than peak valve gradient, which is more hemodynamically dependent. The mean Doppler pressure gradient obtained by echocardiographic examination correlates closely with the mean gradient obtained by the direct measurement during heart catheterization. This applies to both mitral and aortic valve prostheses (12, 13).

One more quantitative parameter used for prosthetic valve evaluation is DVI which is the ratio between the velocity time integral (VTI) of the prosthetic transvalvular flow and the VTI of the left ventricular outflow tract (LVOT): DVI =VTIPrV / VTILVOT. Prosthetic valve dysfunction is suspected when the DVI ratio is reduced (less than 0.3) in a case of prosthetic aortic valve, or increased (greater than 2.2 m/s) in a case of prosthetic mitral valve (13).

The mitral prosthetic opening area is obtained calculating the pressure half-time by the same way as mitral stenosis evaluation. It is called the "effective orifice area" because it reflects the true prosthetic

lumen taking into account that opened closing disks and supporting hinges create a certain obstacle to the blood flow (14, 15). The prosthetic mitral valve effective orifice area should be not less than 2.0 cm². Bileaflet mechanical valves have a larger area than single-tilting disk valves. As a rule the biological prostheses have a larger open area than mechanical prostheses. The prosthetic aortic valve orifice area calculated by continuity equation method should not be less than 1 cm². The main echocardiographic sings indicating mitral valve prosthetic obstruction are listed in the Table 1.

Table 1. Echocardiographic parameters of the significant prosthetic mitral valve obstruction (7, 8, 13, 15, 47)

Thickening or limited mobility of cusps or occluding discs

Narrowed diastolic colour flow through the valve

Pressure half-time >200 ms with diastolic peak velocity ≥2.5 m/s

Change in measurements more than 25% on serial studies

Effective orifice area <1.0 cm²

Mean gradient >10 mm Hg

Difference in EOA from normal >0.35 cm² less than expected (in comparison with normal values for implanted type of the prosthesis)

 $VTI_{MV}/VTI_{LVOT} > 2.5$

Increase in pulmonary artery pressure

EOA – effective orifice area, LVOT – left ventricular outflow tract, MV – mitral valve, VTI – time-velocity integral

The main cause of prosthetic valve thrombosis is insufficient anticoagulant administration (16). Instrumental diagnostic criteria of the mechanical valve thrombosis include:

- 1) limited opening or completely blocked disc movement on the fluoroscopic examination;
- 2) elevated Doppler gradients on the prosthetic valve on transthoracic echocardiography (TTE);
- 3) detection of the thrombus during transesophageal echocardiography (TEE) (Fig. 2).

A thrombus on a prosthetic valve could be rarely visualized during transthoracic examination due to the presence of intense artifacts and ultrasound signal reverberation (17). In most cases prosthetic thrombosis develops rapidly with a dramatic increasing of heart failure manifestations.

TTE examination in these patients reveals an elevated pressure gradient on the prosthesis and a reduced effective orifice area, and occluding clots should be detected using transesophageal examination (18).

Prosthetic mitral insufficiency (regurgitation) is often difficult to diagnose during a transthoracic echocardiography because the ultrasound beams pass through a prosthetic metal structures and discs giving intensive artifacts. There is need to use non-standard scanning planes (19). Performing TTE examination the clinically significant mitral prosthetic regurgitation could be suspected in the presence of next findings: a dilated and hyperkinetic LV; systolic flow convergence on the ventricular side of the prosthesis; increased mitral diastolic E wave velocity (≥2 m/s); mean pressure gradient >6 mm Hg; DVI >2.2; unexplained and/or increasing pulmonary arterial hypertension.

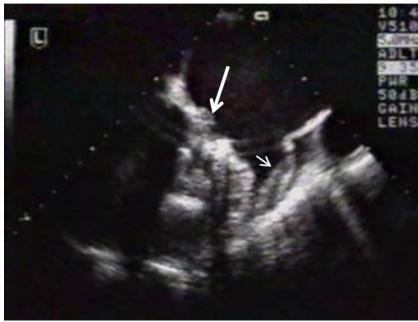

Fig. 2. Transesophageal echocardiography of thrombus obstructing the orifice of mitral valve prosthesis (long arrow). At the same time the thrombus in left atrial appendix is visualized (short arrow).

cases of technically difficult transthoracic examination it is useful to perform TEE. It is possible identify by TEE the origin and underlying mechanism of the regurgitant jets, such as prosthesis formation, dehiscence, pannus thrombus, vegetations, abscess formation or paraprosthetic fistula (20, 21). Color Doppler allows to detect a reverse flow on mitral valve prosthesis at the parasternal left ventricle long-axis view. Continuouswave Doppler (CW) can give an idea of the presence of a reverse flow, but one must be careful not to confuse it with the flow through the aortic valve. Color Doppler allows detecting whether the reverse flow occurs on the prosthetic valve itself or outside its ring (paraprosthetic regurgitation).

Semi-quantitative way of the estimation of the mitral prosthetic or paraprosthetic regurgitation degree is to measure the ratio of maximum area of the regurgitation jet in the left atrium to the left atrium cross-sectional area: the mild degree is less than 20%; moderate degree - 20-40%; severe degree - more than 40%. It is simple but often not accurate. Generally, the estimation of the severity of prosthetic valve regurgitation can be performed similarly to native valve (22). The main Doppler parameters of prosthetic mitral valve regurgitation are presented in Table 2.

Table 2. Doppler criteria for severity of prosthetic mitral regurgitation (15, 47)				
Parameters	Mild	Moderate	Severe	
Color flow jet area	Small, central jet (<4 cm ² or <20% of LA area)	Variable	Large central jet (>8 cm² or >40% of LA area) or variable size wall-impinging jet	
Flow convergence	None or minimal	Intermediate	Large	
Jet density: CW Doppler	Incomplete or faint	Dense	Dense	
Jet contour: CW Doppler	Parabolic	Usually parabolic	Early peaking, triangular	
Pulmonary venous flow	Systolic dominance	Systolic blunting	Systolic flow reversal	
Quantitative parameters				
Vena contracta width, cm	<0.3	0.3-0.59	≥0.6	
Regurgitant volume, mL/beat	<30	30-59	≥60	
Regurgitant fraction, %	<30	30-49	≥50	
Effective regurgitant orifice area, cm ²	<0.20	0.20-0.49	≥0.50	
LA – left atrium				

However, limited data exist on the validation and application of different quantitative echo-parameters such as the effective regurgitant orifice area, width of the regurgitant jet or the vena contracta and calculated regurgitant volumes in the context of valvular prosthesis (23). That is why a multiparametric echocardiographic approach should be reasonable in connection with clinical presentation.

There are many observations that 3D-Echo is superior to two-dimensional TEE in the assessment of mitral paravalvular fistulas and regurgitant jets providing detailed visual information regarding precise localization and analysis of the leak size and shape (24, 25).

The main echocardiographic parameters indicating the severe aortic valve prosthetic obstruction are listed in the Table 3.

Table 3. Echocardiographic indices of the severe obstruction of replaced aortic valve (7, 8, 13, 15, 47)

Thickening or limited mobility of cusps or occluding discs

Calculated by Doppler method effective orifice area (EOA) >0.35 cm² less than expected (in comparison with normal values for implanted type of prosthesis)

Narrowed systolic colour flow through the valve

Change in measurements more than 25% on serial studies

In a case of the previous data absence:

- Effective orifice area (EOA) < 0.8 cm²
- Peak velocity (V max) ≥4.0 ms
- Mean pressure gradient ≥35 mm Hg
- Acceleration time of systolic flow >100 ms

Aortic prosthetic regurgitation could also be evaluated by the ratio of the proximal jet width to the LVOT diameter at the same level: a mild degree - 1-24%; moderate degree - 25-46%; moderate-to-severe degree - 47-64%; severe degree - over 65%. The reverse flow through the aortic valve prosthesis can be clearly seen in color Doppler mode on a short-axis plane at the level of the left ventricular outflow tract. The neck of the jet visualization in a short-axis view allows determination of the circumferential extent of paravalvular regurgitation. A regurgitant jet area

occupying less than 10% of the sewing ring or stent circumference corresponds to mild, 10-20% - moderate, and more than 20% suggests severe reverse flow. Prosthetic rocking visible on biplane image is usually associated with dehiscence more than 40% (26, 27). In a case of multiple jets, the estimation of regurgitation severity becomes a difficult task. The recommended Doppler parameters for evaluation of the severity of prosthetic aortic valve regurgitation are presented in Table 4.

Table 4. Doppler parameters for evaluation of the severity of prosthetic aortic valve regurgitation (15, 47)				
Parameters	Mild	Moderate	Severe	
Jet width in central jets	Narrow (≤ 25%)	Intermediate (26-64%)	Large (≥65%)	
(%LVOT diameter): Color				
Jet density: CW Doppler	Incomplete or faint	Dense	Dense	
Jet deceleration rate	Slow (>500)	Variable (200-500)	Steep (<200)	
(PHT, ms): CW Doppler				
LVOT flow vs pulmonary	Slightly increased	Intermediate	Greatly increased	
flow: PW Doppler				
Diastolic flow reversal in	Absent or brief early	Intermediate	Prominent, holodiastolic	
the descending aorta:	diastolic			
PW Doppler				
Quantitative parameters				
Regurgitant volume,	<30	30-59	≥60	
mL/beat	730	30-33	200	
Regurgitant fraction, %	<30	30-49	≥50	
CW – continuous wave, LVOT – left ventricular outflow tract, PHT – pressure half-time, PW- pulse wave				

The most common drawback of the transcatheter implanted prosthetic aortic valve is regurgitant flow. First of all paravalvular leakage could be a consequence of incomplete apposition of the valvular prosthesis to the aortic annulus. Transvalvular regurgitation occurs as a result of restricted leaflet motion or leaflet destruction and improper sizing or overdilatation of the valve during the implantation. If the prosthesis has been implanted too low in the aortic position a special form of regurgitation termed supraskirtal could develop (28-31).

Infective endocarditis could be a cause of prosthetic valve dysfunction (Fig. 3). Its main echocardiographic manifestations include vegetation, thrombi on the replaced valve structures, dehiscence of the prosthetic ring, abscesses, pseudoaneurysms, fistulas and paravalvular regurgitation (32, 33). It should be kept in mind that insignificant paravalvular jets often happen even in the absence of endocarditis. The sensitivity of TEE in the detection of thrombi and vegetation in prosthetic valve infective endocarditis is much more higher (almost 90%) than transthoracic method (not more than 40%) (34-36).

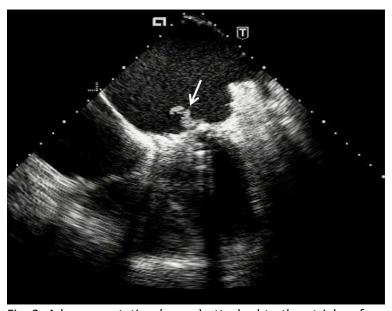

Fig. 3. A long vegetation (arrow) attached to the atrial surface of mitral valve prosthesis visible by transesophageal echocardiography

One more cause of prosthetic valve dysfunction is pannus formation. Pannus is a connective tissue progressively growing into the orifice of the prosthesis gradually obstructing it (1, 37). pathophysiology seems to be explained by a chronic inflammation that results in the gradual and late clinical presentation looking like a thrombosis. But the correct diagnosis of pannus is critically important for choosing a treatment method since fibrinolytic agents could resolve thrombosis and have no effect on pannus (38). Cases of pannus are possible to diagnose mostly by TEE (Fig. 4). According to the published data, the incidence of this complication is 1.6%-2% in the different series and occurs exclusively in mechanical prostheses more often in the aortic position (39, 40).

A tricuspid valve prosthetic stenosis may be suspected in the presence of abnormal morphology and limited mobility of the leaflets in combination with a transvalvular peak velocity greater than 1.7 m/sec, mean gradient exceeding 6 mm Hg and a pressure halftime more than 230 msec (41).

Mostly prosthetic pulmonary valves have been implanted in pediatric patients with congenital heart disease. Usually for this purpose surgeons use different homo- and heterografts. When a prosthetic stenosis develops marked thickening or immobility of the cusps, high transvalvular peak velocity, the presence of a depressed right ventricular function or elevated right ventricular systolic pressure could be revealed by echocardiographic examination. In the presence of severe pulmonary prosthetic valve insufficiency, it is possible to identify a right ventricle volume overload signs (15).

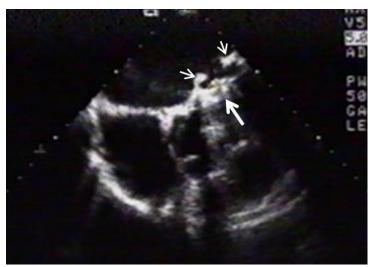

Fig. 4. Pannus formation from the atrial side of mitral valve prosthesis (short arrows) visualized by transesophageal echocardiography. Partially opened prosthetic disk is limited in its movement by thrombus (long arrow).

In a patient with a prosthetic aortic valve, a high peak systolic pressure gradient on it may also indicate that the size of the prosthesis is not consistent with the cardiac output (too small diameter of the prosthesis – patient-prosthesis mismatch – PPM). In these cases, TEE allows to find out that the prosthesis itself operates normally and there are no signs of thrombosis, pannus growing or infectious lesions. The widely used parameter for PPM identification is the indexed effective orifice area (calculated prosthetic EOA divided by the patient's body surface area). A value of indexed EOA <0.6 cm²/m² for aortic prosthetic valve and <0.9 cm²/m² for mitral valve suggests a severe PPM (42, 43).

In patients with a narrow ascending aorta (diameter <3cm), the moderately elevated pressure gradient by Doppler could be explained by pressure recovery phenomenon (44). By fact, the net gradient is lower and to approve this calculation of energy loss index is useful (45). Therefore, in patients with small aorta it could be possible an overestimation of prosthetic valve stenosis (46).

The deterioration of the clinical condition of a patient with a prosthetic heart valve may occur not only due to the prosthesis dysfunction but also due to other cardiac causes. Therefore, an echocardiographic examination should include the assessment of native valves, the size of the heart chambers and ventricular function, pulmonary artery pressure, the presence of

left atrium thrombosis and fluid in the pericardial cavity.

In all cases suspicious for prosthetic valve dysfunction the transesophageal echocardiography is indicated. This method is highly sensitive in detecting of small clots and vegetations, in addition, it helps to localize regurgitation jets properly and assess the severity of regurgitation more precisely (47).

Therefore, the complete echocardiographic evaluation of prosthetic valves includes:

- 1) a two-dimensional examination, which does not provide enough information, but can show clear a prosthetic dehiscence;
- 2) spectral Doppler examination allowing to calculate the pressure gradients in cases of prosthetic obstruction (thrombus, pannus, large vegetations) and calculate the effective orifice area;
- 3) color Doppler helping in detection of valvular and paravalvular regurgitation;
- 4) transesophageal echocardiography as a particularly valuable and sensitive method allowing the visualization of thrombi, vegetations, pannus and regurgitant jets.

Peer-review: Internal and external **Conflict of interest:** None to declare.

Authorship: Y.I.

Acknowledgement and funding: None to declare.

References

- 1. Baumgartner H, Falk V, Bax JJ, De Bonis M, et al. 2017 ESC/EACTS Guidelines for the management of valvular heart disease. The Task Force for the Management of Valvular Heart Disease of the European Society of Cardiology (ESC) and the European Association for Cardio-Thoracic Surgery (EACTS). Eur Heart J2017; 38: 2739-91.
- 2. Pibarot P, Dumesnil JG. Prosthetic heart valves: Selection of the optimal prosthesis and long-term management. Circulation 2009; 119: 1034–408.
- 3. Daniel Y Cheung, Bin Duan, Jonathan T. Butcher. Current progress in tissue engineering of heart valves: multiscale problems, multiscale solutions. Expert Opin Biol Ther 2015; 15: 1155-72.
- 4. Lichtenstein SV, Cheung A, Ye J, Thompson CR, Carere RG, Pasupati S, et al. Transapical transcatheter aortic valve implantation in humans: Initial clinical experience. Circulation. 2006; 114: 591–6.
- 5. Walther T, Simon P, Dewey T, Wimmer-Greinecker G, Falk V, Kasimir MT, et al. Transapical minimally invasive aortic valve implantation: Multicenter experience. Circulation 2007; 116: I240-5.
- 6. Tanis W, Budde RPJ, van der Bilt IAC, Delemarre B, Hoohenkerk G, van Rooden J-K, et al. Novel imaging strategies for the detection of prosthetic heart valve obstruction and endocarditis. Neth Heart J 2016; 24: 96–107.
- 7. Salamon J, Munoz-Mendoza J, Liebelt JJ, Taub CC. Mechanical valve obstruction: Review of diagnostic and treatment strategies. World J Cardiol 2015; 7: 875–81.
- 8. Sordelli C, Severino S, Ascione L, Coppolino P, Caso P. Echocardiographic assessment of heart valve. J Cardiovasc Echogr 2014; 24: 103–13.
- 9. Jamieson WR, Cartier PC, Allard M, Boutin C, Burwash IG, Butany J, et al. Surgical management of valvular heart disease 2004. Can J Cardiol 2004; 20: 7E–120E.
- 10. Vesey JM, Otto CM. Complications of prosthetic heart valves. Curr Cardiol Rep 2004; 6: 106–11.
- 11. Wei-Guo Ma, Bin Hou, Adiljan Abdurusul, Ding-Xu Gong, et al. Dysfunction of mechanical heart valve prosthesis: experience with surgical management in 48 patients. J Thorac Dis 2015; 7: 2321–9.
- 12. Dumesnil JG, Honos GN, Lemieux M, Beauchemin J. Validation and applications of mitral prosthetic valvular areas calculated by Doppler echocardiography. Am J Cardiol. 1990; 65: 1443–8.

- 13. Chambers JB. The echocardiography of replacement heart valves. Echo Res Pract 2016; 3: R35–R43.
- 14. Butchart EG, Gohlke-Barwolf C, Antunes MJ, Tornos P, De Caterina R, Cormier B, et al. Working Groups on Valvular Heart Disease, Thrombosis, and Cardiac Rehabilitation and Exercise Physiology, European Society of Cardiology. Recommendations for the management of patients after heart valve surgery. Eur Heart J 2005; 26: 2463–71.
- 15. Zoghbi WA, Chambers JB, Dumesnil JG, Foster Ε, Gottdiener JS, Grayburn PA, Recommendations for evaluation of prosthetic valves with echocardiography and Doppler ultrasound: A report from the American society echocardiography's guidelines and standards committee and the task force on prosthetic valves, developed in conjunction with the American College of Cardiology Cardiovascular Imaging Committee, Cardiac Imaging Committee of the American Heart Association, the European Association Echocardiography, a registered branch of the European Society of Cardiology, the Japanese Society of Echocardiography and the Canadian Society of Echocardiography, endorsed by the American College Cardiology Foundation, American Heart Association. European Association of Echocardiography, a registered branch of the European Society of Cardiology, the Japanese Society of Echocardiography, and Canadian Society of Echocardiography. J Am Soc Echocardiogr 2009; 22: 975-1014.
- 16. Cannegieter SC, Rosendaal FR, Briet E. Thromboembolic and bleeding complications in patients with mechanical heart valve prostheses. Circulation. 1994; 89: 635–41.
- 17. Gürsoy MO, Kalçık M, Yesin M, Karakoyun S, Bayam E, Gündüz S, Özkan M. A global perspective on mechanical prosthetic heart valve thrombosis: Diagnostic and therapeutic challenges. Anatol J Cardiol 2016; 16: 980–9.
- 18. Tanis W, Budde RP.J, van der Bilt IAC, Delemarre B, et al. Novel imaging strategies for the detection of prosthetic heart valve obstruction and endocarditis. Neth Heart J. 2016; 24: 96–107.
- 19. Ionescu A, Fraser AG, Butchart EG. Prevalence and clinical significance of incidental paraprosthetic valvar regurgitation: a prospective study using transoesophageal echocardiography. Heart. 2003; 89: 1316–21.
- 20. Vitarelli A, Conde Y, Cimino E, Leone T, D'Angeli I, D'Orazio S, Stellato S. Assessment of severity of mechanical prosthetic mitral regurgitation by transoesophageal echocardiography. Heart 2004; 90: 539–44.

- 21. Kliger C, Eiros R, Isasti G, Einhorn B, Jelnin V, Cohen H, et al. Review of surgical prosthetic paravalvular leaks: Diagnosis and catheter-based closure. Eur Heart J 2013; 34: 638–49.
- 22. Zoghbi WA, Enriquez-Sarano M, Foster E, Grayburn PA, Kraft CD, Levine RA, et al. American Society of Echocardiography. Recommendations for evaluation of the severity of native valvular regurgitation with two-dimensional and Doppler echocardiography. J Am Soc Echocardiogr 2003; 16: 777–802.
- 23. Hahn R. Mitral prosthetic valve assessment by echocardiographic guidelines. Cardiol clinic 2013; 31: 287-309.
- 24. Shiota T. Role of modern 3D echocardiography in valvular heart disease. Korean J Intern Med 2014; 29: 685–702.
- 25. Kronzon I, Sugeng L, Perk G, Hirsh D, Weinert L, Garcia Fernandez MA, et al. Real-time 3-dimensional transesophageal echocardiography in the evaluation of post-operative mitral annuloplasty ring and prosthetic valve dehiscence. J Am Coll Cardiol 2009; 53: 1543-7.
- 26. Roudaut R, Serri K, Lafitte S. Thrombosis of prosthetic heart valves: Diagnosis and therapeutic considerations. Heart 2007; 93: 137–42.
- 27. Vitarelli A, Conde Y, Cimino E, Leone T, D'Angeli I, D'Orazio S, et al. Assessment of severity of mechanical prosthetic mitral regurgitation by transoesophageal echocardiography. Heart 2004; 90: 539-44.
- 28. Mohammadi S, Tchana-Sato V, Kalavrouziotis D, Voisine P, Doyle D, Baillot R, et al. Long-term clinical and echocardiographic follow-up of the Freestyle stentless aortic bioprosthesis. Circulation 2012; 126: S198–204.
- 29. Gotzmann M, Korten M, Bojara W, Lindstaedt M, Rahlmann P, Mügge A, et al. Long-term outcome of patients with moderate and severe prosthetic aortic valve regurgitation after transcatheter aortic valve implantation. Am J Cardiol 2012; 110: 1500–6.
- 30. Di Martino LFM, Vletter WB, Ren B, Schultz C, et al. Prediction of paravalvular leakage after transcatheter aortic valve implantation. Int J Cardiovasc Imaging 2015; 31: 1461-8.
- 31. Capodanno D, Petronio AS, Prendergast B, Eltchaninoff H, Eltchaninof H, Vahanian A, et al. Standardised definitions of structural deterioration and valve failure in assessing long-term durability of transcatheter and surgical aortic bioprosthetic valves a consensus statement from the European Association of Percutaneous Cardiovascular Interventions (EAPCI) endorsed by the European

- Society of Cardiology (ESC) and the European Association for Cardio-Thoracic Surgery (EACTS). Eur Heart J 2017; 38: 3382-90.
- 32. Baddour LM, Wilson WR, Bayer AS, Fowler VG Jr, Tleyjeh IM, Rybak MJ, et al. Infective Endocarditis in Adults: Diagnosis, Antimicrobial Therapy, and Management of Complications: A Scientific Statement for Healthcare Professionals From the American Heart Association. Circulation 2015; 132: 1435-86.
- 33. Vered Z, Mossinson D, Peleg E, Kaplinsky E, Motro M, Beker B. Echocardiographic assessment of prosthetic valve endocarditis. Europ Heart J 1995; 16 Suppl B: 63–7.
- 34. Jessurun C, Mesa A, Wilansky S. Utility of transesophageal echocardiography in infective endocarditis. A review. Tex Heart Inst J 1996; 23: 98–107.
- 35. Rap MI, Chacko A. Optimising the use of transoesophageal echocardiography in diagnosing suspected infective endocarditis. Acta Cardiol 2015; 70: 487-91.
- 36. Tanis W, Budde PJR, van der Bilt IAC, Delemarre B, et al. Novel imaging strategies for the detection of prosthetic heart valve obstruction and endocarditis. Neth Heart J 2016; 24: 96–107.
- 37. Aoyagi S, Nishimi M, Kawano H, Tayama E, Fukunaga S, Hayashida N, et al. Obstruction of St Jude Medical valves in the aortic position: significance of a combination of cineradiography and echocardiography. J Thorac Cardiovasc Surg 2000; 120: 142-7.
- 38. Rizzoli G, Guglielmi C, Toscano G, Pistorio V, Vendramin I, Bottio T, et al. Reoperations for acute prosthetic thrombosis and pannus: an assessment of rates, relationship and risk. Eur J Cardiothorac Surg 1999; 16: 74-80.
- Barbetseas J, Nagueh SF, Pitsavos C, 39. **Toutouzas** PK, Quiñones MA, Zoghbi WA. Differentiating thrombus from pannus formation in obstructed mechanical prosthetic valves: evaluation of clinical, transthoracic and transesophageal echocardiographic parameters. J Am Coll Cardiol 1998; 32: 1410-7.
- 40. Vitale N, Renzulli A, Agozzino L, Pollice A, Tedesco N, de Luca Tupputi Schinosa L, Cotrufo M. Obstruction of mechanical mitral prostheses: analysis of pathologic findings. Ann Thorac Surg 1997; 63: 1101-6.

- 41. Zoghbi WA, Enriquez-Sarano M, Foster E, Grayburn PA, Kraft CD, Levine RA, et al. American Society of Echocardiography. Recommendations for evaluation of the severity of native valvular regurgitation with two-dimensional and Doppler echocardiography. J Am Soc Echocardiogr 2003; 16: 777–802.
- 42. Lam BK, Chan V, Hendry P, Ruel M, Masters R, Bédard P, et al. The impact of patient-prosthesis mismatch on late outcomes after mitral valve replacement. J Thorac Cardiovasc Surg 2007;133: 1464–73.
- 43. Ruel M, Rubens FD, Masters RG, Pipe AL, Bedard P, Hendry PJ, et al. Late incidence and predictors of persistent or recurrent heart failure in patients with aortic prosthetic valves. J Thorac Cardiovasc Surg 2004; 127: 149–59.
- 44. Baumgartner H, Khan S, DeRobertis M, Czer L, Maurer G. Discrepancies between Doppler and catheter gradients in aortic prosthetic valves in vitro:

- A manifestation of localized gradients and pressure recovery. Circulation 1990; 82: 1467-75.
- 45. Levine RA, Jimoh A, Cape EG, McMillan S, Yoganathan AP, Weyman AE. Pressure recovery distal to a stenosis: Potential cause of gradient "overestimation" by Doppler echocardiography. J Am Coll Cardiol 1989; 13: 706–15.
- 46. Vandervoort PM, Greenberg NL, Powell KA, Cosgrove DM, Thomas JD. Pressure recovery in bileaflet heart valve prostheses. Localized high velocities and gradients in central and size orifices with implications for Doppler-catheter gradient relation in aortic and mitral position. Circulation 1995; 92: 3464-72.
- 47. Lancellotti P, Pibarot P, Chambers J, Edvardsen T, Delgado V, Dulgheru R, et al. Recommendations for the imaging assessment of prosthetic heart valves. A report from the European Association of Cardiovascular Imaging endorsed by the Chinese Society of Echocardiography. Eur Heart J Cardiovasc Imaging 2016; 17: 589–90.