QUIZ: ELECTROPHYSIOLOGY

A 27-year-old patient with episodes of syncope and short episodes of documented tachycardia.

What is the possible cause of syncope?

1. Scar-related ventricular tachycardia

- 2. Atrial flutter with 1:1 conduction
- 3. Pre-excited atrial fibrillation
- 4. Antidromic AVRT

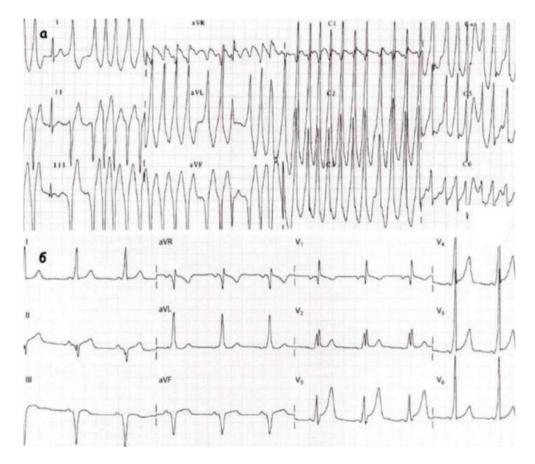

Figure 1. Electrocardiogram tracings

Ayan Abdrakhmanov, Zhandos Esilbayev Department of Interventional Arrhythmology National Research Cardiac Surgery Center

Astana, Kazakhstan

Peer-review: Internal

Authorship: A.A. and Z.E. equally contributed to preparation of quiz

Conflict of interest: None to declare

Acknowledgement and funding: None to declare