Quiz: Echo imaging

Case

A 55 years old male patient with severe coronary artery disease was sent to our echocardiography lab for preoperative evaluation. Figure 1 and 2 were taken from his echo recordings (video 1 and 2). What is the differential diagnosis in such picture?

A. A dilated aortic root

B. A dilated coronary sinus with possible persistent left superior vena cava

C. Ostium primum atrial septal defect

D. A flail mitral valve

Zehra Ilke Akyildiz¹, Oben Baysan²

¹Private Cardiology Clinic, İzmir, Turkey

²Guven Hospital, Ankara, Turkey **Peer-review:** Internal and external **Conflict of interest:** None to declare **Authorship:** Z.I.A, O.B. are equally contributed to management of case and preparation of article **Acknowledgement and funding:** None to declare

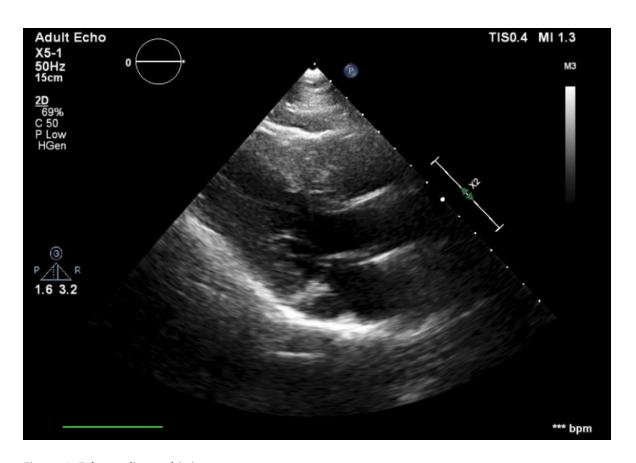

Figure 1. Echocardiographic image Video 1. Echocardiographic images

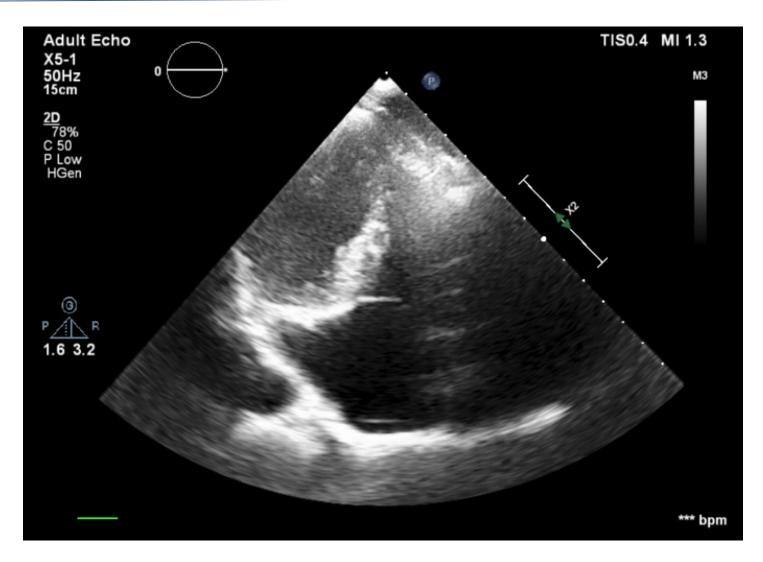

Figure 2. Echocardiographic image Video 2. Echocardiographic images