## Letter to the Editor

## Answer to Letter to the Editor: Multimodality imaging of a left ventricular mass.

**Dear Editor** 

We thank authors of the letter for their attention (1). We kindly appreciate their knowledge and experience. Of course, myxoma is a possible explanation, but without a biopsy, we cannot be sure about the histological structure of the cardiac mass.

Sincerely yours, Sergey Yakovlev Moscow City hospital named after I.V. Davidovsky,

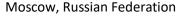

Peer-review: Internal

Conflict of interest: None to declare

Authorship: S.Y

Acknowledgments and funding: None to declare

1.Abakirova G. Letter to the Editor: Multimodality imaging of a left ventricular mass. Heart Vess Transplant

2021; 5: DOI: 10.24969/hvt.2021.280



Ala-Archa gorge, Kyrgyzstan, 2020. Aliya Kadyrova, Bishkek, Kyrgyzstan

Address for Correspondence: Sergey Yakovlev, Moscow City hospital named after I.V. Davidovsky, Moscow, Russian Federation Email: dr.s.yakovlev@gmail.com Mobile: +79161884244

Received: 01.11.2021 Accepted: 02.11.2021 Copyright© 2021 Heart, Vessels and Transplantation Doi: 10.24969/hvt.2021.281